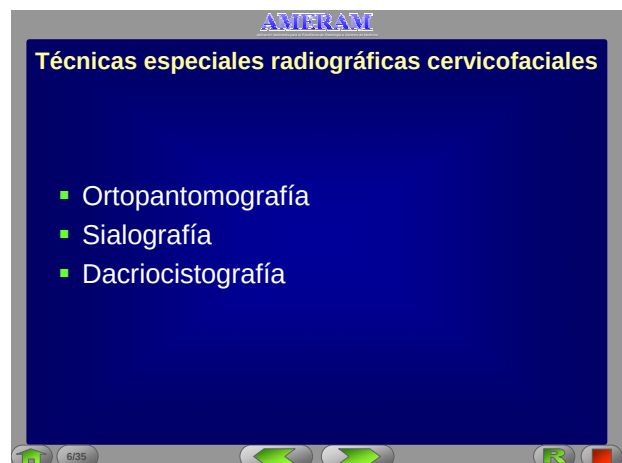
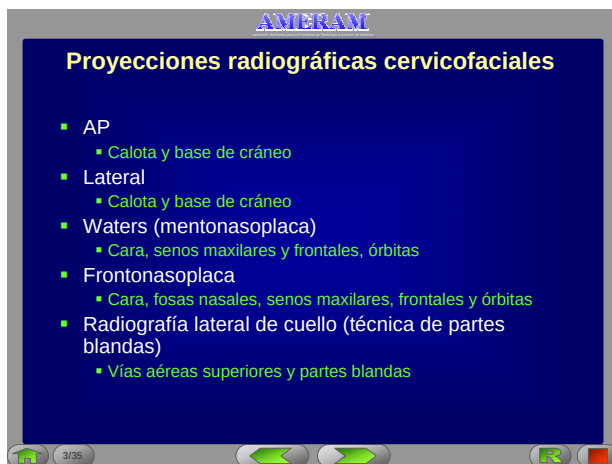
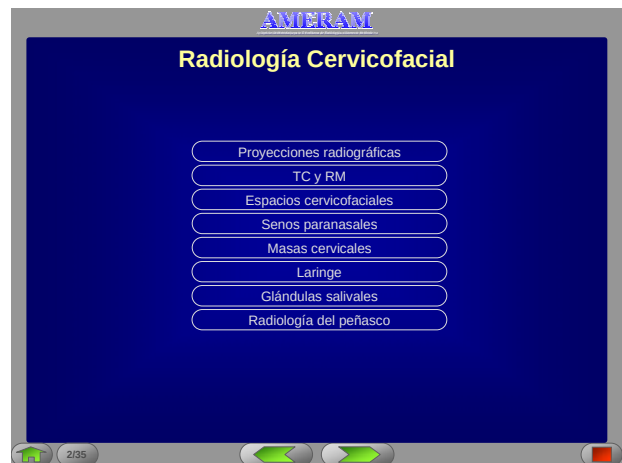
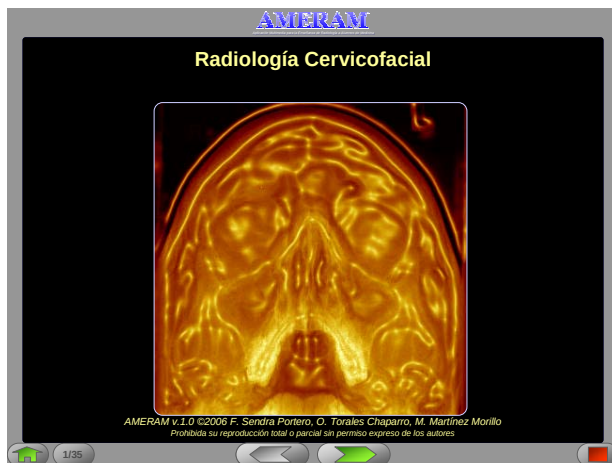
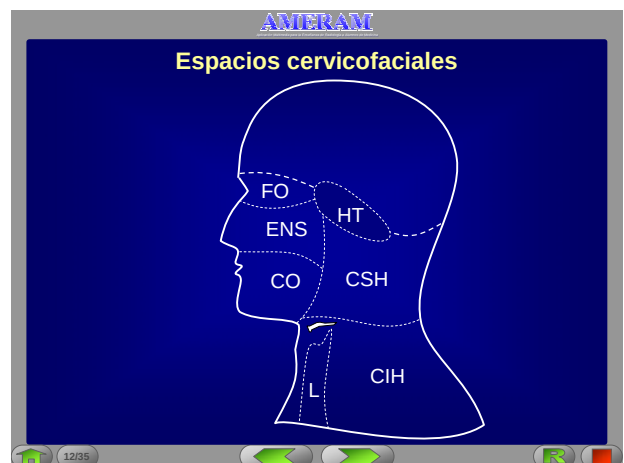
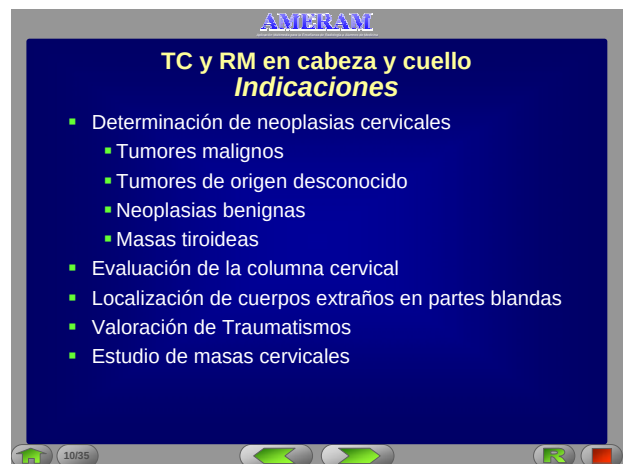
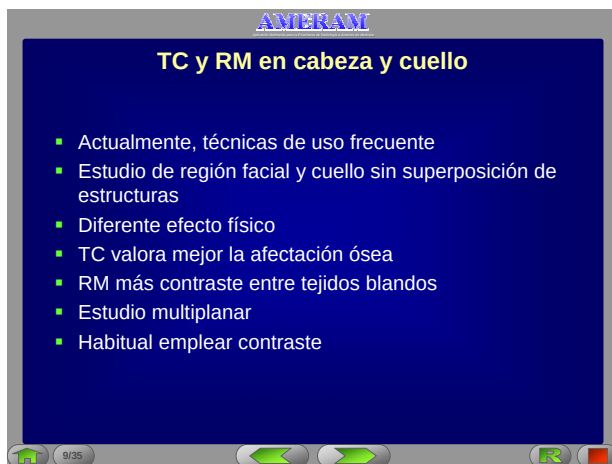
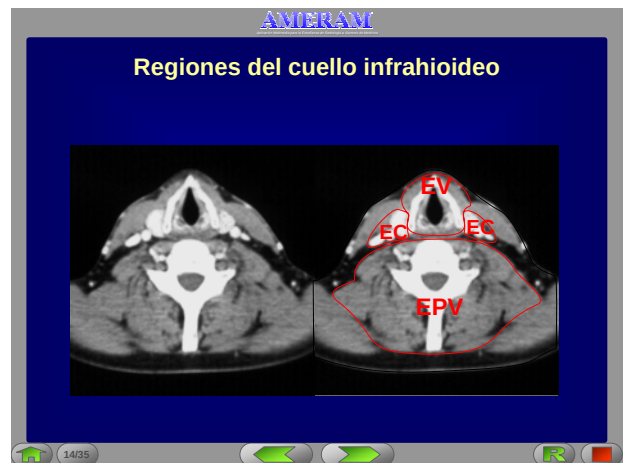
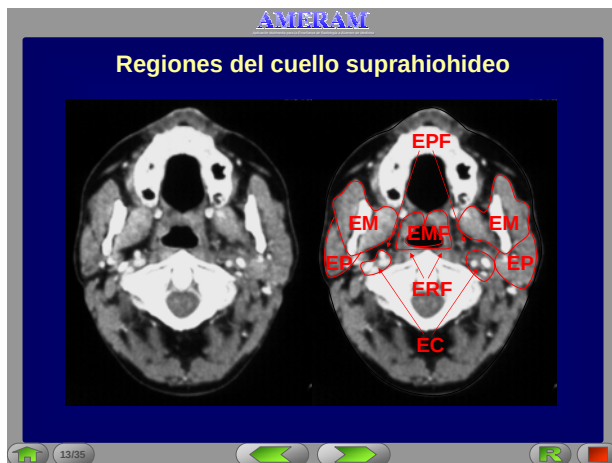








AMERAM

Senos paranasales
Lesiones en radiología convencional

- Malformaciones
 - La neumatización se desarrolla entre 3-15 años
- Traumatismos
 - Mejor TC
- Procesos inflamatorios
 - Sinusitis
- Masas sinusales
 - Quistes, pólipos, mucocelos, tumores (B, M)

15/35

